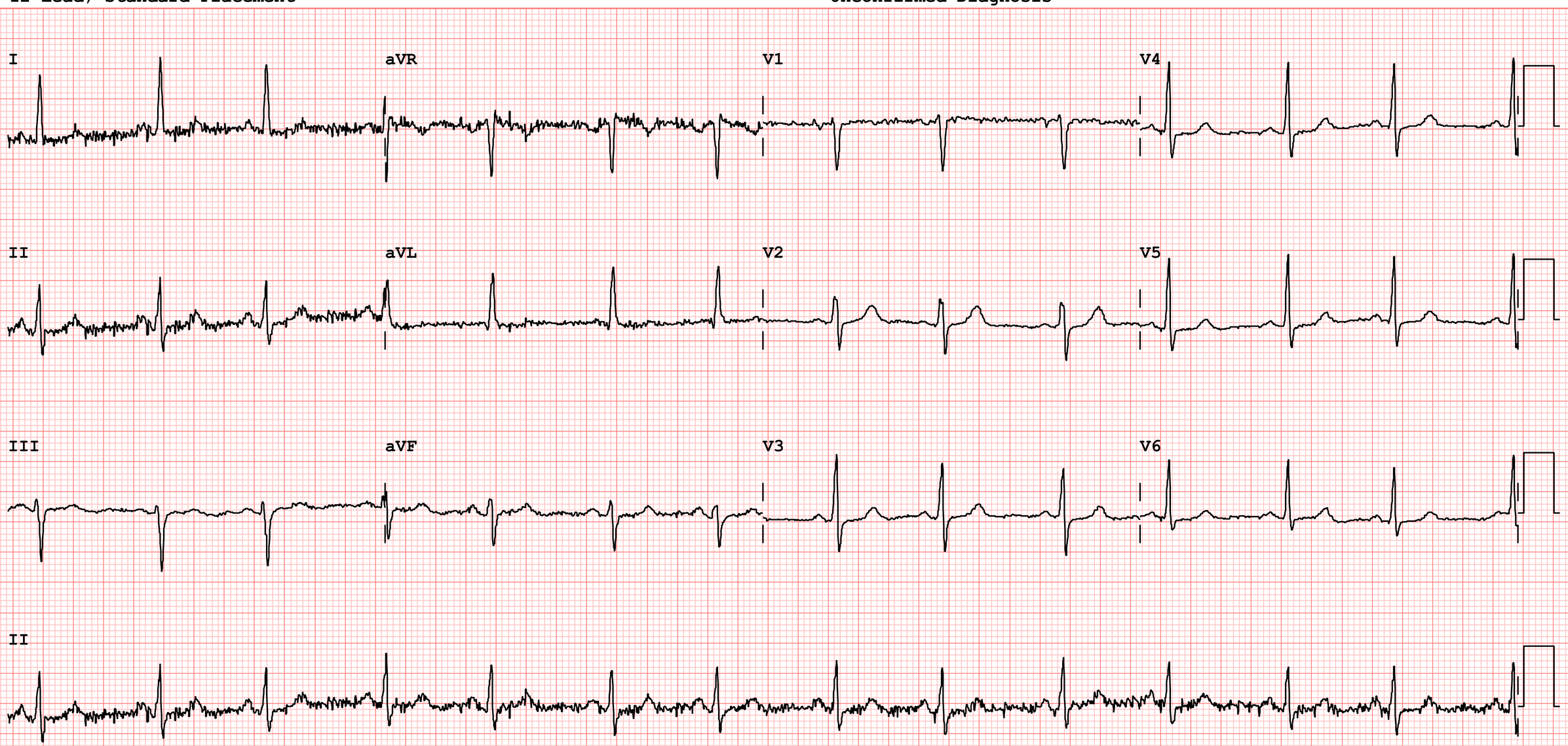
SURAM PRAMEELA 15/12/2020 13:13:53

70 Years Female SRINIVASA HEART CENTRE,HNK,WGL.

Rate	81	. SINUS RHYTHM	normal P axis, V-rate 50- 99
RR	741	. ABNORMAL R-WAVE PROGRESSION, EARLY TRANSITION	QRS area>0 in V2
PR	134		
QRSD	103		
QT	370		
QTcB	430		
QTcF	409		
--AXIS--			
P	50		
QRS	-5		
T	62		

- OTHERWISE NORMAL ECG -

12 Lead; Standard Placement Unconfirmed Diagnosis



Device: Speed: 25 mm/sec Limb: 10 mm/mV Chest: 10.0 mm/mV F 60~ 0.15-150 Hz 100B CL P?